

Eye exam with indirect ophthalmoscopy for diagnosis of disseminated tuberculosis in patients with HIV/AIDS

David Heiden, Todd P Margolis, Alan Lowinger, et al.

Br J Ophthalmol 2013 97: 668-669 originally published online February 16, 2013 doi: 10.1136/bjophthalmol-2012-302610

Updated information and services can be found at: http://bjo.bmj.com/content/97/5/668.full.html

These include:

References	This article cites 6 articles http://bjo.bmj.com/content/97/5/668.full.html#ref-list-1
Email alerting service	Receive free email alerts when new articles cite this article. Sign up in the box at the top right corner of the online article.

Notes

To request permissions go to: http://group.bmj.com/group/rights-licensing/permissions

To order reprints go to: http://journals.bmj.com/cgi/reprintform

To subscribe to BMJ go to: http://group.bmj.com/subscribe/

Eye exam with indirect ophthalmoscopy for diagnosis of disseminated tuberculosis in patients with HIV/AIDS

To the Editor The choroidal tubercle (figure 1) may be the most common manifestation of ocular tuberculosis (TB), and one of the earliest signs of disseminated infection.¹ Fuchs described the value of eye examination for detection of choroidal tuberculosis in his textbook over a century ago. About half a century later, an autopsy study of miliary tuberculosis in children found that eye examination exceeded chest radiography in diagnostic sensitivity: choroidal tubercles were found in 25/48 (52.1%) of children; positive chest radiography in 18/52 (34.6%).²

In the AIDS era, there have been conflicting reports about ocular TB. For instance, in India, a retrospective AIDS case series from a tertiary care eye referral centre in Chennai reported it occurring rarely, in under 2% of patients,³ whereas, a prospective cross-sectional study from an AIDS clinic in Mumbai reported ocular TB in 23.5% of patients.⁴

Disseminated TB occurs frequently in HIV patients with low CD4 counts, has a high mortality rate, and can be so difficult to diagnose that up to half the cases may not be diagnosed correctly until autopsy.⁵ Thus, there is a compelling need for better diagnostic tools.

We propose that eye examination for detection of choroidal TB is a neglected

tool, and may provide a rapid way to diagnose disseminated TB in a meaningful number of patients with low CD4 counts, potentially reducing morbidity and mortality. To support this concept, we report the prevalence of choroidal TB in a wide sampling of patients with advanced HIV in resource-poor settings.

METHODS

We retrospectively reviewed the charts of 1137 consecutive eye examinations of HIV/ AIDS patients in eight countries (22 different clinical settings). Inclusion criteria were CD4 count <100 cells, or WHO clinical stage 4 disease. A single experienced ophthalmologist trained in uveitis (DH) performed all examinations by dilated indirect ophthalmoscopy, as part of a series of clinical training programs. Because these were not research settings, and there was no access to supporting ophthalmic diagnostic tools or opportunity for clinical follow-up, we conservatively assigned a diagnosis of ocular TB only in patients with characteristic clinical findings, and only if the patient had a prior clinical TB diagnosis. About half of all patients were being treated, or had been treated, for TB.

RESULTS

Choroidal TB was diagnosed in 66/1137 (5.8%) AIDS patients. Fifty-eight of these 66 patients (87.9%) had no visual complaints (table 1).

DISCUSSION

We frequently observed clinical evidence of choroidal TB in HIV/AIDS populations with high TB prevalence. Of particular interest, almost 90% of these patients had no ocular symptoms.

Our findings are consistent with earlier observations that choroidal tuberculosis is a valuable clinical sign of disseminated TB,^{$1 \ 2 \ 4$} and suggests that indirect

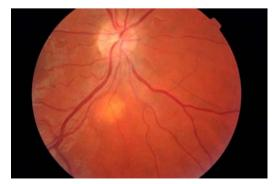

Figure 1 Retinal photograph of a choroidal tubercle from a patient with HIV/AIDS who died of disseminated tuberculosis. This figure is only reproduced in colour in the online version.

 Table 1
 Choroidal TB with and without eye symptoms in a consecutive series of HIV/AIDS patients in locations of high TB prevalence in eight different countries

Country and year(s)	Patients screened (n)	Patients with choroidal TB (n)	'Subgroup' with eye symptoms
Cambodia (2004, 2008)	140	4	1
Uganda (2005)	35	2	0
South Africa (2005)	84	6	0
Myanmar (2006, 2007, 2008, 2009, 2011, 2012)	536	37	5
Thailand (2006, 2007)	98	2	0
Laos (2007)	33	1	0
China (2008, 2009, 2010)	151	8	0
Russia (2011, 2012)	60	6	1
8 Countries (2004–2012)	1137	66/1137 (5.8%)	8/66 (12.1%)

ophthalmoscopy should be part of the initial basic TB evaluation for patients with low CD4 counts. However, the value of dilated ophthalmoscopic exams to detect disseminated TB needs to be properly evaluated through additional studies in current clinical settings, in which other causes of choroidal lesions could also be assessed. We need to compare standard and new TB diagnostic tests, TB clinical diagnostic algorithms, and indirect ophthalmoscopy supported by retinal photography, in a prospective study in patients who first present with CD4 < 100, or WHO clinical stage 4 disease, prior to initiation of antiretroviral therapy (ART).

Unfortunately, patients with low CD4 counts and high risk of opportunistic infections ('late presenters') continue to be part of the challenge of the HIV/AIDS epidemic in sub-Saharan Africa, Southeast Asia, and Eastern Europe, regions with high TB prevalence. In Myanmar, appropriately HIV/AIDS clinicians trained (nonophthalmologists) perform dilated indirect ophthalmoscopy for detection of cytomegalovirus (CMV) retinitis as part of routine care.⁶ HIV/AIDS patients with disseminated tuberculosis might be diagnosed and treated earlier if, with appropriate training, this physical examination strategy is extended, and careful attention is devoted to detection of choroidal TB at the same time as screening for CMV retinitis.

David Heiden,^{1,2} Todd P Margolis,³ Alan Lowinger,⁴ Peter Saranchuk⁵

¹Department of Ophthalmology, California Pacific Medical Center, San Francisco, California, USA

²Seva Foundation, Center for Innovation in Eye Care, Berkeley, California, USA

³Francis⁵ I. Proctor Foundation, UCSF Medical School, University of California San Francisco, San Francisco, California, USA ⁴Department of Ophthalmology, California Pacific Medical Center, San Francisco, California, USA ⁵South African Medical Unit (SAMU), Operational Centre Brussels (OCB), Médecins Sans Frontières (MSF), Cape Town, South Africa

Correspondence to Dr David Heiden, Department of Ophthalmology, California Pacific Medical Center, San Francisco, CA, USA; Seva Foundation, Center for Innovation in Eye Care, Berkeley, CA, USA; 641 Clayton Street, San Francisco, CA 94117, USA; davidheiden@ gmail.com

Acknowledgements The figure, a retinal photograph of a choroidal tubercle from a patient with HIV/AIDS who died with disseminated tuberculosis, was provided by, and is used with the permission of, Dr Tamara Khizniak, Botkins Hospital for Infectious Diseases, and the Departments of Ophthalmology and Pathology, Pavlov Medical School, St Petersburg, Russia.

Contributors David Heiden conceived and designed the study, was primarily responsible for collection, analysis and interpretation of the data, provided the original draft of the letter and gave final approval to the version published. Todd Margolis contributed to analysis and interpretation of the data, revision of the paper, and approved the final version. Alan Lowinger contributed to acquisition, analysis and interpretation of the data, initial drafting of the paper, and approved the final version. Peter Saranchuk contributed to acquisition, analysis and interpretation of the data, revision of the paper, and approved the final version.

Competing interests None.

Provenance and peer review Not commissioned; externally peer reviewed.

Correction notice This article has been corrected since it was first published Online First. David Heiden is now listed as the first author of the paper.

To cite Heiden D, Margolis TP, Lowinger A, et al. Br J Ophthalmol 2013;97:668–669.

Published Online First 16 February 2013

Br J Ophthalmol 2013;**97**:668–669. doi:10.1136/bjophthalmol-2012-302610

REFERENCES

- 1 Thompson MJ, Albert DM. Ocular tuberculosis. Arch Ophthalmol 2005;123:844–9.
- 2 Emery JL, Lorber J. Radiological and Pathological correlations of Miliary Tuberculosis of lungs in

children, with special reference to choroidal tubercles. *Br Med J* 1950;1:702–4.

- 3 Babu RB, Sudharshan S, Kumarasamy N, et al. Ocular Tuberculosis in Acquired Immunodeficiency Syndrome. Am J Ophthalmol 2006;142: 413–18.
- 4 Mehta S, Gilada IS. Ocular Tuberculosis in Acquired Immune Deficiency Syndrome (AIDS). *Ocul Immunol Inflamm* 2005;13:87–9.
- 5 Smith MB, Boyars MC, Veasey S, et al. Generalized tuberculosis in the acquired immune deficiency syndrome, a clinicopathologic analysis based on autopsy findings. Arch Pathol Lab Med 2000;124:1267–74.
- 6 Tun N, London N, Kyaw MK, et al. CMV retinitis screening and treatment in a resource-poor setting: three-year experience from a primary care HIV/AIDS programme in Myanmar. JIAS 2011; 14:41.